# Interstitial brachytherapy for internal mammary node in breast cancer: A case report

Subhas Pandit, MD<sup>1</sup>, Simit Sapkota, MD<sup>1</sup>, Sundar Suwal, MD<sup>2</sup>, Abish Adhikari, MD<sup>3</sup>, Prakriti Karki, BSc Microbiology<sup>4</sup>, Anjani Kumar Jha, MD<sup>3</sup>

<sup>1</sup>Department of Clinical Oncology, Kathmandu Cancer Center, Bhaktapur, Nepal, <sup>2</sup>Department of Radiology and Imaging, Tribhuvan University Teaching Hospital, Nepal, <sup>3</sup>Department of Radiation Oncology, Kathmandu Cancer Center, Bhaktapur, Nepal, <sup>4</sup>Department of Research, Kathmandu Cancer Center, Bhaktapur, Nepal

Address of department and institution the research was conducted: Department of Radiation Oncology, Kathmandu Cancer Center, Tathali, Bhaktapur, Nepal

# Abstract

This case study reports the feasibility, safety, and efficacy of interstitial brachytherapy for internal mammary nodal recurrence in a 68-year-old woman with triple-negative breast cancer. The patient had previously undergone mastectomy followed by chemotherapy and radiotherapy. However, an internal mammary node was discovered during a routine follow-up a year later, which was confirmed as metastatic carcinoma by fine needle aspiration, with no other metastatic lesions. The patient underwent interstitial brachytherapy under ultrasound and computed tomography (CT) guidance, with a prescribed dose of 20 Gray in one fraction. Follow-up CT scan imaging over a 2-year period of treatment showed a complete resolution of internal mammary node. Therefore, brachytherapy may be considered a potential treatment option for cases of isolated internal mammary node recurrence in breast cancer.

J Contemp Brachytherapy 2023; 15, 3: 229–233 DOI: https://doi.org/10.5114/jcb.2023.129016

Key words: breast cancer, interstitial brachytherapy, internal mammary, computed tomography scan guide.

# Purpose

Following initial local and regional treatment of breast cancer, nearly 30% of patients will experience a recurrence of the disease [1]. Recurrences can be classified as local recurrence confined to the chest wall, regional relapse, including ipsilateral axillary, supraclavicular, or internal mammary nodal (IMN) metastasis, and distant metastases, especially to bones and viscera. Although IMN recurrence along with other metastases is common, isolated IMN recurrence is rare [2].

A meta-analysis has shown that loco-regional radiotherapy, including regional nodal irradiation, significantly reduces the risk of loco-regional recurrence, breast cancer (BC) mortality, and overall mortality in node-positive patients [3]. However, the inclusion of IMN chain in regional nodal irradiation is controversial. 15-year results of the EORTC 22922/10925 trial, which included patients with positive axillary nodes or medial/central tumors, showed a significant reduction in BC recurrence and mortality, but no difference in overall survival using irradiation of IMN and medial supraclavicular region [4]. Similarly, a Danish Breast Cancer Group study showed that prophylactic IMN treatment as part of loco-regional radiotherapy in node-positive patients reduced the risk of distant recurrence and death from breast cancer, thereby improving long-term survival. However, in this study, patients with left-sided tumors did not receive IMN radiotherapy because of concerns about cardiac toxicity [5].

Another randomized trial from South Korea did not find significant disease-free survival advantage with IMN irradiation (IMNI), except for patients with medial and centrally located tumors [6]. According to a recent systematic review and meta-analysis, IMNI is associated with a statistically significant improvement in survival in high-risk patients; although, the magnitude of clinical benefits is questionable [7].

These studies support the routine use of IMNI for right-sided medio/central breast tumors. However, its routine use on left-sided tumors, which are associated with increased cardiac toxicity, is still debatable [5].

Oligo-metastatic disease has been described in BC. Given the likelihood of limited spread, it is possible to achieve prolonged survival, and in 2-3% of cases, cure with aggressive metastasis-directed therapy [8]. Stereo-tactic ablative radiotherapy (SABR) is the preferred method of metastatic-directed therapy, and is used specifically for oligo-metastases from BC to the brain, liver, lung, and

Address for correspondence:Dr. Subhas Pandit, Department of Clinical Oncology, Kathmandu CancerICenter, Bhaktapur, Nepal, □ e-mail:dr.subhas@kccrc.orgdr.subhas@kccrc.org

Received: 28.04.2023 Accepted: 14.06.2023 Published: 27.06.2023 spine, with excellent local control [9]. Oligo-metastases to lymph nodes are less well-studied in BC; however, there is evidence suggesting using SABR with excellent local control, especially in supraclavicular lymph nodes [10].

There is no standard salvage strategy for IMN recurrence. The present case report described the use of image-guided interstitial brachytherapy (brachy-ablation) as a promising therapeutic option for internal mammary node recurrence in triple-negative BC patients. Interstitial brachytherapy is a highly precise and minimally invasive radiation therapy technique that utilizes percutaneous needles or catheters to deliver high doses of radiation to a specific area, while limiting exposure to surrounding healthy tissue.

#### Case presentation

In April 2019, a 68-year-old woman presented with a 3 cm tumor at the 8 o'clock position in the lower inner quadrant of her left breast with a single mobile axillary node. A fine needle aspiration was done, which showed infiltrating ductal carcinoma. The patient subsequently underwent a modified radical mastectomy surgery. Histopathology report showed infiltrating ductal carcinoma grade 2 and a single positive axillary node without extracapsular extension, with a pathological stage of T2N1M0 and negative for ER/PR and Her2/neu. The patient underwent chemotherapy and radiotherapy consisting of 3 cycles of 5-fluorouracil, epirubicin, and cyclophosphamide (FEC), followed by 3 cycles of paclitaxel every three

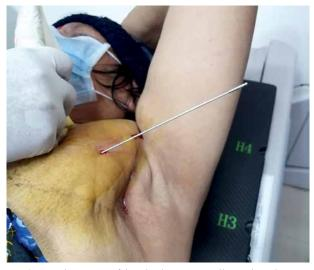

Fig. 1. Placement of brachytherapy needle under ultrasound guidance

weeks. Subsequently, she received post-mastectomy radiotherapy to the chest wall, and supraclavicular fossa at a dose of 50 Gy in 25 fractions over 5 weeks with a 6 MV photon beam and a 1 cm bolus to the chest wall every alternate day. Field arrangement for the chest wall was the standard tangential pair, and no attempt was made to deliberately cover the internal mammary area. The supraclavicular area was treated with a direct anterior beam.

In December 2020, a single oval-shaped internal mammary node recurrence was reported during a routine follow-up CT scan. The enlarged node measured 14 × 11 mm in size, and was located in the extra-pleural space in the parasternal position, posterior to the left second costal cartilage, and just lateral to the left internal mammary vessels. A fine needle aspiration of the lump was performed from the node, which revealed the presence of metastatic carcinoma. A staging CT scan of the chest, abdomen, and pelvis as well as a bone scan were performed, with no other metastatic lesions detected. The measured CA15-3 level was 24 U/ml. Positron emission tomography/computed tomography (PET-CT) could not be performed due to unavailability.

Considering the patient's desire to have only local therapy and to avoid intravenous systemic chemotherapy, we opted to treat her with interstitial brachytherapy. The procedure was thoroughly explained to the patient, and informed consent was obtained. The procedure was carried out in a CT-scan room equipped with both a CT scan (Toshiba Alexion, Japan) and ultrasonography (Samsung HS40, Korea). The lesion was localized, and the patient underwent the procedure with local anesthesia only using lignocaine infiltrated into the overlying soft tissue. Under ultrasound guidance using a high-frequency linear transducer and Doppler mode, a single brachytherapy needle was safely inserted percutaneously into the internal mammary lymph node (Figure 1). This approach facilitated visualization of the internal mammary vessels separately from the lymph node and minimized the risk of hemorrhage. A 17-gauge, 200 mm in length, CT scan-compatible stainless-steel needle was used, which was advanced beyond the lesion, taking into account 4 mm dead space at the tip. The position of the needle within the lymph node and in relation to adjacent vessels and lung parenchyma was confirmed by a CT scan. The applicator was secured in position using dental putty. No other immobilization device was utilized during the treatment. The resulting 1 mm pitch CT images were then transferred to planning system (BrachyVision version 15, Varian, USA). Gross tumor volume (GTV) and normal structures were delineated, and a treatment plan

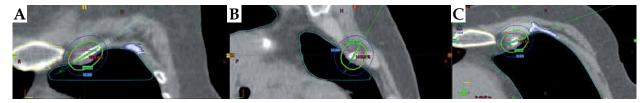

**Fig. 2.** Representative CT scans (**A**) coronal, (**B**) sagittal, and (**C**) transverse from the treatment planning system with an isodose line covering the target and surrounding organs at risk. Pink line indicates gross tumor volume, green line denotes  $D_{100\%}$ , and blue line shows  $D_{50\%}$ 

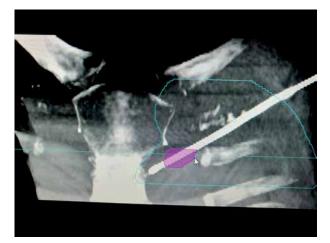

Fig. 3. Planning CT scan of the patient showing the brachytherapy needle and target volume, indicated by pink line

was designed to deliver a dose of 20 Gy (EQD<sub>2</sub> 50 Gy,  $\alpha/\beta = 10$ ) to the periphery of the lesion (Figures 2A-C, 3). The source was loaded up to 2 cm with a 2 mm step size,

**Table 1.** Measurement of dose to organ at risk(OAR)

Structure (reference point)	Nominal dose (Gy)	2 Gy equivalent ( $\alpha/\beta$ = 3) (Gy)
Epidermis (0.1 mm below skin surface)	1.72	1.63
Dermis (2.5 mm below skin surface)	1.87	1.83
Sub-dermis (5 mm below skin surface)	2.23	2.34
Sternum (D <sub>2cc</sub> )	1.29	
Ribs (D <sub>2cc</sub> )	0.73	

and manual optimization was performed to ensure that the prescribed isodose covered 100% of GTV. The GTV,  $V_{150\%}$  dose, and  $V_{200\%}$  dose were determined to be 1.4 cc, 1.20 cc, and 0.94 cc, respectively. Doses to organs at risk were measured (Table 1). Pulmonary tissue volume receiving more than 20 Gy EQD<sub>2</sub> ( $\alpha/\beta = 3$ ) was 5.61 cc.

The treatment plan was then transferred to high-doserate (HDR) remote afterloader unit with an iridium-192

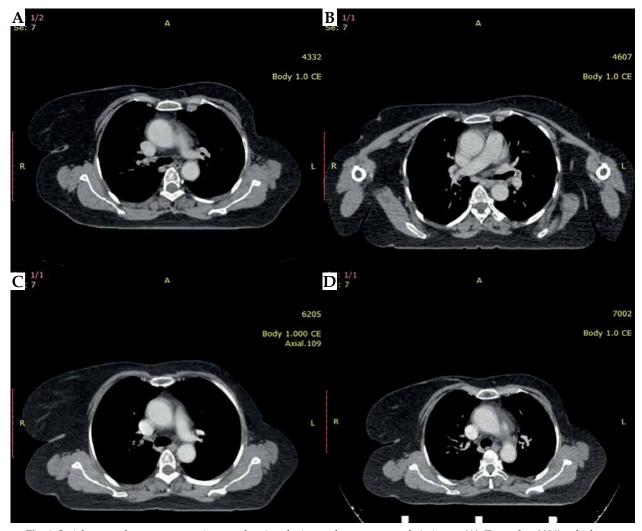

Fig. 4. Serial pre- and post-treatment images showing the internal mammary node in image (A) (December 2020), which progressively decreased in image (B) (February 2021), and is not visible in images (C) (December 2021), and (D) (May 2022)

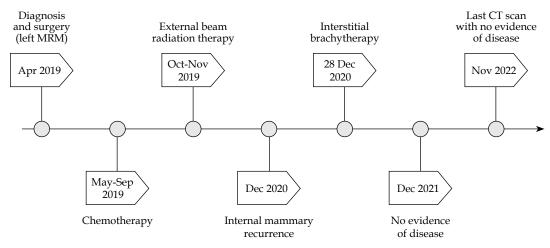

Fig. 5. Treatment course of the patient

source (GammaMed iX, USA), and radiation was delivered. Once the radiation delivery was completed, the needle was promptly removed. The radiation delivery time was 6 minutes, and the overall time from the needle insertion to removal was 70 minutes. The patient was admitted overnight for observation, during which she experienced minimal pain controlled with ibuprofen. The patient tolerated the procedure well with no adverse effects, and was discharged the following day after a chest X-ray to check for pneumothorax.

Following brachytherapy, the patient was prescribed oral capecitabine as systemic therapy for one year in adherence with the international consensus guidelines for advanced breast cancer, specifically addressing the recommendation for regional recurrence [11].

## Clinical outcome

During the follow-up CT imaging in April 2021, an 8.5 x 5.5 mm oval-shaped left internal mammary node was identified, which was significantly reduced in size compared to the pre-treatment scan. Subsequent CT scans were performed in December 2021 and May 2022, which showed a complete response, and her most recent scan done 2 years after the procedure continues to show a complete response (Figure 4A-D). The patient is being closely monitored for any signs of recurrence. There is no long-term adverse effect pertaining to brachytherapy.

### Discussion

Earlier findings have revealed that metastases to IMN have been found to occur in the range of 4% to 65% of cases, with a higher likelihood in medially located tumors and those with heavy axillary nodal burden. Possible risk factors associated with IMN metastasis include positive axillary nodes, medial location of the tumor, and age < 35 years [12-15].

The use of regional nodal radiotherapy, including internal mammary region, in breast cancer is still unclear in terms of indications and treatment volume. Its potential benefit for node-positive (N1-2) patients, as recommended by recent meta-analyses, is found to be limited by its toxicities, such as radiation pneumonitis and radiation exposure to the heart [16-18]. Moreover, most recurrences are common in the supraclavicular fossa, followed by the axilla, unlike IMN failure. The increased dose to the lungs and heart is due to the additional radiotherapy portal to cover IMN node [19, 20]. Darby *et al.* reported that increasing the dose of irradiation to the heart by 1 Gy was associated with an increased risk of ischemic heart disease of approximately 7% [21]. Therefore, the benefit of prophylactic IMN irradiation, especially in low-risk cases with the added risk of lung and cardiac dose, does not seem justified.

Internal mammary nodal recurrence without distant metastases has a more favorable prognosis than patients with distant metastases, although it is very uncommon. Therefore, aggressive local radiotherapy is recommended as a salvage therapy for these patients with IMN recurrence [11, 22].

To date, only a single-case report by Kishi *et al.* has described the novel use of interstitial brachytherapy in this setting. The authors applied brachytherapy as a boost treatment for the internal mammary node following adjuvant external beam radiation, and used hyaluronic acid as a spacer to decrease the skin dose. In our experience with recurrent cases, we have employed this treatment modality without the use of a spacer, while ensuring that the skin dose remains within safe limit for effective delivery of brachytherapy. The use of a spacer may not be necessary in all cases, and can be individualized based on skin dosimetry [23].

Although SABR may be a potential alternative treatment for internal mammary lymph node metastases, current literature supporting its use is lacking. Moreover, chest wall pain and rib fractures are recognized side effects [24], and the access to SABR is limited in resource-limited countries. It is therefore essential to assess the potential benefits and risks of each treatment modality on a case-by-case basis. This evaluation should take into account individual patient's factors and available resources to determine the most appropriate treatment option for each patient. Selection of oligo-metastatic patients, especially with low tumor burden, long disease-free interval, and good performance status for aggressive treatment with local ablative therapy, has been shown to improve outcomes. Our paper supports this hypothesis of treating well-selected oligo-metastatic patients with curative intent therapy [25].

PET-CT scanner was unavailable in our case, despite the fact that this imaging modality has significant therapeutic implications in the management of radiation therapy for breast cancer [26].

### Conclusions

Interstitial brachytherapy should be considered as a potential treatment option for internal mammary node recurrence in breast cancer. The procedure is safe and well-tolerated, and early results suggest that it is effective for local control. Further studies are needed to determine the long-term efficacy of this treatment modality.

#### Disclosure

The authors report no conflict of interest.

#### References

- Colleoni M, Sun Z, Price KN et al. Annual hazard rates of recurrence for breast cancer during 24 years of follow-up: Results from the International Breast Cancer Study Group Trials I to V. J Clin Oncol 2016; 34: 927-935.
- Chen L, Gu Y, Leaw S et al. Internal mammary lymph node recurrence: rare but characteristic metastasis site in breast cancer. *BMC Cancer* 2010; 10: 479.
- EBCTCG (Early Breast Cancer Trialists' Collaborative Group). Effect of radiotherapy after mastectomy and axillary surgery on 10-year recurrence and 20-year breast cancer mortality: meta-analysis of individual patient data for 8135 women in 22 randomised trials. *Lancet* 2014; 383: 2127-2135.
- Poortmans PM, Weltens C, Fortpied C et al. Internal mammary and medial supraclavicular lymph node chain irradiation in stage I-III breast cancer (EORTC 22922/10925): 15-year results of a randomised, phase 3 trial. *Lancet Oncol* 2020; 21: 1602-1610.
- 5. Thorsen LBJ, Overgaard J, Matthiessen LW et al. Internal mammary node irradiation in patients with node-positive early breast cancer: Fifteen-year results from the Danish Breast Cancer Group Internal Mammary Node Study. J Clin Oncol 2022; 40: 4198-4206.
- Kim YB, Byun HK, Kim DY et al. Effect of elective internal mammary node irradiation on disease-free survival in women with node-positive breast cancer: A randomized phase 3 clinical trial. *JAMA Oncol* 2022; 8: 96-105.
- Korzets Y, Levitas D, Grubstein A et al. Efficacy and safety of the addition of internal mammary irradiation to standard adjuvant radiation in early-stage breast cancer: A systematic review and meta-analysis. *Curr Oncol* 2022; 29: 6657-6673.
- Palma DA, Louie AV, Rodrigues GB. New strategies in stereotactic radiotherapy for oligometastases. *Clin Cancer Res* 2015; 21: 5198-5204.
- Al-Shafa F, Arifin AJ, Rodrigues GB et al. A review of ongoing trials of stereotactic ablative radiotherapy for oligometastatic cancers: Where will the evidence lead? *Front Oncol* 2019; 9: 543.
- Trovo M, Furlan C, Polesel J et al. Radical radiation therapy for oligometastatic breast cancer: Results of a prospective phase II trial. *Radiother Oncol* 2018; 126: 177-180.

- Cardoso F, Paluch-Shimon S, Senkus E et al. 5th ESO-ESMO international consensus guidelines for advanced breast cancer (ABC 5). Ann Oncol 2020; 31: 1623-1649.
- Colleoni M, Zahrieh D, Gelber RD et al. Site of primary tumor has a prognostic role in operable breast cancer: The International Breast Cancer Study Group experience. *J Clin Oncol* 2005; 23: 1390-1400.
- Huang O, Wang L, Shen K et al. Breast cancer subpopulation with high risk of internal mammary lymph nodes metastasis: analysis of 2,269 Chinese breast cancer patients treated with extended radical mastectomy. *Breast Cancer Res Treat* 2008; 107: 379-387.
- 14. Freedman GM, Fowble BL, Nicolaou N et al. Should internal mammary lymph nodes in breast cancer be a target for the radiation oncologist? *Int J Radiat Oncol* 2000; 46: 805-814.
- Buchholz TA. Internal mammary lymph nodes: to treat or not to treat. Int J Radiat Oncol 2000; 46: 801-803.
- 16. Jia S, Liu Z, Zhang J et al. Can internal mammary lymph nodes irradiation bring survival benefits for breast cancer patients? A systematic review and meta-analysis of 12,705 patients in 12 studies. *Radiat Oncol* 2021; 16: 42.
- Taylor CW, Wang Z, Macaulay E et al. Exposure of the heart in breast cancer radiation therapy: A systematic review of heart doses published during 2003 to 2013. *Int J Radiat Oncol* 2015; 93: 845-853.
- Choi J, Kim YB, Shin KH et al. Radiation pneumonitis in association with internal mammary node irradiation in breast cancer patients: An ancillary result from the KROG 08-06 study. J Breast Cancer 2016; 19: 275-282.
- Zhao X, Tang Y, Wang S et al. Locoregional recurrence patterns in women with breast cancer who have not undergone post-mastectomy radiotherapy. *Radiat Oncol* 2020; 15: 212.
- Strom EA, Woodward WA, Katz A et al. Clinical investigation: Regional nodal failure patterns in breast cancer patients treated with mastectomy without radiotherapy. *Int J Radiat Oncol* 2005; 63: 1508-1513.
- Darby SC, Ewertz M, McGale P et al. Risk of ischemic heart disease in women after radiotherapy for breast cancer. *N Engl J Med* 2013; 368: 987-998.
- 22. Xu AJ, DeSelm CJ, Ho AY et al. Overall survival of breast cancer patients with locoregional failures involving internal mammary nodes. *Adv Radiat Oncol* 2019; 4: 447-452.
- Kishi K, Tanino H, Sonomura T et al. Novel eradicative highdose rate brachytherapy for internal mammary lymph node metastasis from breast cancer. World J Radiol 2012; 4: 443-449.
- Bongers EM, Haasbeek CJA, Lagerwaard FJ et al. Incidence and risk factors for chest wall toxicity after risk-adapted stereotactic radiotherapy for early-stage lung cancer. J Thorac Oncol 2011; 6: 2052-2057.
- Kwapisz D. Oligometastatic breast cancer. Breast Cancer Tokyo Jpn 2019; 26: 138-146.
- 26. Ng SP, David S, Alamgeer M et al. Impact of pretreatment combined 18F-fluorodeoxyglucose positron emission tomography/computed tomography staging on radiation therapy treatment decisions in locally advanced breast cancer. *Int J Radiat Oncol* 2015; 93: 111-117.